# **Forbes Disease: A Case Report**

Ara R<sup>a</sup>, Alam MZ<sup>b</sup>, Ahmed S<sup>c</sup>

## **Abstract**

Glycogen storage disease (GSD) type 3 (Forbes disease) is an autosomal recessive inborn error of metabolism caused by loss of function mutations of the glycogen debranching enzyme (Amylo- 1, 6-glucosidase [AGL]) and (oligo-1,4-1,4-glucanotransferase) gene, which is located at chromosome band 1p21.2. GSD 3 is characterized by the storage of structurally abnormal glycogen, termed limit dextrin, in both skeletal and cardiac muscle and/or liver, with great variability in resultant organ dysfunction. Here we describe a 16 year-old boy diagnosed as a case of epilepsy at the ageof 8. He presented to us with inadequately controlled seizure, profound proximal weakness, hepatosplenomegaly and right-sided ballotable kidney. The final diagnosis of glycogen storage disease was made by clinical features, lab reports and liver histopathology that revealed PAS positive diastase labile glycogen accumulation within swollen hepatocytes. The particular interest of this paper is to present a case of glycogen storage disease and demonstrate the difference between that entity and other storage diseases.

Key words: Forbes disease, glycogen storage disease, type 3 GSD

(BIRDEM Med J 2017; 7(1): 60-63)

#### Introduction

A glycogen storage disease results from the absence of enzymes that ultimately convert glycogen compounds to glucose. Enzyme deficiency results in glycogen accumulation in tissues. In many cases, the defect has systemic consequences, but in some cases, the defect is limited to specific tissues. Most patients experience muscle symptoms, such as weakness and cramps, although certain GSDs manifest as specific syndromes, such as hypoglycemic seizures or cardiomegaly<sup>1</sup>. There are a number of sub-divisions of GSD. In this report our main focus is GSD 3 because it is compatible with our case. In 1928, Snappes and van Creveld provided the first description of 2 patients with GSD type 3. Both patients had hepatomegaly and reduced ability to

**Author Informations** 

- Dr. Rowsan Ara, Associate Professor, Department of Medicine, Green Life Medical College
- Dr. Md. Zahid Alam, Associate Professor, Department of Cardiology, BIRDEM
- Dr. Sharmin Ahmed, Assistant Professor, Department of Medicine, Green Life Medical College

Address of correspondence: Dr. Rowsan Ara, Associate Professor, Department of Medicine, Green Life Medical College. Email: tajingdong04@yahoo.com

 mobilize hepatic glycogen stores. In 1953, Forbes provided an extensive clinical description of a third patient with GSD type 3 and suggested that the glycogen in both liver and muscle tissues had an abnormal structure<sup>2</sup>. Illingworth and Cori isolated the glycogen from the tissues of this patient and showed that it had extremely short outer chains<sup>3</sup>. This structure had previously been termed a limit dextrin by Cori and Cori. They predicted that the patient's condition was caused by a debranching enzymedeficiency. In 1956, Cori and Cori specifically demonstrated the enzyme deficiency in GSD type 3<sup>4</sup>.

Although Snappes and van Creveld'spatients with GSD type3 were the first individuals in whom a defect in glycogen metabolism was reported, Cori and Cori demonstrated in 1952 that the absence of glucose-6-phosphatase activity was the enzyme defect in GSD I (von Gierkedisease). Indeed, GSD I was the first inborn error of metabolism in which the precise enzyme defect was identified<sup>3</sup>.

## Case Report

A 16 year-old boy was diagnosed as a case of epilepsy at the age of 8 and was on regular use of anti epileptic drugs. The boy got himself admitted with the complaints

of inadequately controlled seizure and gradual deterioration of intellect for last one year along with profound proximal weakness for preceding eight months.

On examination he had coarsefacies, hepatospenomegaly, right sided ballotablekidney and scoliosis. He was hemodynamically stable. On investigation, complete blood count revealed-Hb-14.2 gm/dl, ESR-5mmin 1st hour, WBC-9×10<sup>9</sup>/L with Polymorph-60%, Lymphocyte-33%, Eosinophil-3%, Monocyte-9%, Platelet count-2,20×10<sup>9</sup>/L, UrineMicroscopy revealed Proteinuria (+). His fasting blood sugar was 4.2 mmol/ 1, S. SGPT – 265 unit/L, alkaline phosphatase-903 unit/ L, SCalcium – 8.7 mg/dl, S phosphate – 5.6 mg/dl, S Lactate- 18 mg/dl, S CPK-1327 unit/L, EMG - primary muscle disease, X-ray Lumbosacral spine revealed dysostosismultiplex involving thoracolumbar vertebrae with kyphoscoliosis (fig-1), USG 0f whole abdomen showed hepatosplenomegaly (Liver was 20 cm with mildly increased ecogenicity and spleen was mildly enlarged) and size of bothkidneys were at the upper normal limit. Echocardiography revealed basal and midseptum was hypokinetic with EF – 55%, MRI of brain, CT scan of head and EEG werenormal. Liver histology with hematoxylineeosineand PAS stained reaction demonstrated - PAS positive diastase labile glycogen

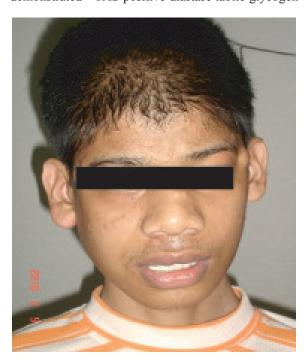

**Figure-1**: Appearance of the patient: Coarsefacies.

particles accumulated within the swollen hepatocytes, liver architecture was distorted suggestive of chronic hepatitis progressing to cirrhosis (fig 2 & 3).

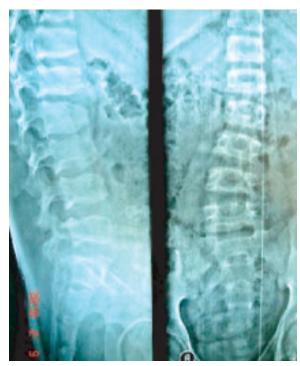

**Figure-2**: X-ray Lumbosacral spine revealed Dysostosis multiplex involving thoracolumbar vertebrae with kyphoscoliosis.

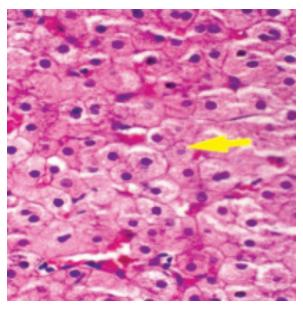

**Figure-3**: *H&E X 400* showing swollen heptocytes with cytoplasmic rarefaction and glycogenated nuclei

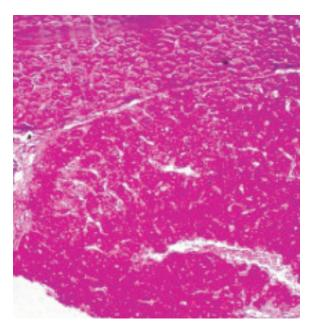

**Figure 4**: PAS X 100 showing glycogen stained hepatocyte with PAS stain

## Discussion

Approximately 80% of patients are glycogen debranching enzyme (GDE) deficient in both liver and muscle (type IIIa) and 15% of patients have GDE absent in liver but retained in muscle (type IIIb). It presents in early childhood and has an incidence of 1:50,000 to 1:70,000<sup>2</sup>. Our case also presented in early childhood. Liver, skeletal muscle and heart are the main organs involved in various levels of severity. In our case allthe three organs were involved along with renal involvement. Gross hepatomegaly, hypoglycemia, seizures and growth retardation are the main presentations in type 3 GSD. Our case also had similar presentation except growth retardation. Majority of the cases with hepatic involvement present with protruded abdomen because of gross hepatomegaly and also have raised serum aminases and serum cholesterol. During childhood and early adulthood the symptoms seems to regress and normal adulthood appears in most patients except few cases who may develop cirrhosis with or without sequelae of portal hypertension<sup>5</sup>. Therefore hepatological follow up is required during adulthood. This was very much applicable for ourcase as his liver histopathology showed distorted architecture with features of early cirrhosis. The serum concentration of uric acid, lactate and ketones were normal. Deficiency

of amylo-1-6 glucosidase can be demonstrated in one of the following tissue, leukocytes, erythrocytes, liver, muscle, fibroblast or chorionic villi<sup>6,7</sup>. In our patient we could not perform erythrocyte glycogen content as well as amylo-1-6 glucosidase activity in leukocyte as these assays are not available in Bangladesh.

The considered differential diagnoses for the case was firstly tuberous sclerosis, as he presented with seizure, mild mental retardation with acoarse facies. It was easily excluded by the absence of any structural abnormality in brain as well as in skin. Our second differential was Mucopolysaccharidoses (Hunter) because of his coarse facies, mild mental retardation, hepatosplenomegalyand skeletal abnormality. But it was also excluded by liver biopsy report.

His skeletal abnormality can be explained by drug induced osteomalacia(prolong use of multiple anti epileptic drugs). Anticonvulsants induced osteomalacia is not commonly recognized complication following long term antiepileptic medication. The frequency of problem is related to the non ambulatory patientsreceiving high dose of anticonvulsant (phenobarbitone, phenytoin, and carbamazepine) medications for several years with suboptimal intake of vitamin D as well as limited exposure to sunlight<sup>8</sup>. Biochemical evidences of osteomalacia were alteration of serum Calcium, Phosphate, Alkaline phosphatase and radiological changes. Diagnosis was established by exclusion of other causes particularly malabsorbtion, renal and hepatic diseases. Though our patient had no evidence of malabsorbtion but he had significant abnormality in hepatic and renal function tests. So the cause of osteomalacia in our patient was notconfirmed weather it was solely anticonvulsant induced or a feature of combined abnormality.

The third differential was GSD type I (von Gierke disease) as both type I and type 3 share overlapping features<sup>9</sup>. But it was excluded by the absence of severe hypoglycemia and normal S lactate, uric acid and urinary ketone level.

The recommended treatment for GSD type 3 comprises frequent high protein feedings during the day and a high protein snack at night; energy is distributed as 45% carbohydrates, 25% protein and 30% fat<sup>2</sup>. Carbohydratesshould be given frequently round the clock when the patient is young. Gastric drip feeding at

night may be introduced in the infant if hypoglycemia is a problem<sup>10</sup>. Uncooked corn starch therapy can be started in the older child and is very useful<sup>11</sup>. Our patient was explained to take feeds of corn starch every two hours with rice and lentils in between the meals.

The prognosis for a relatively normal life is good. But when there is evidence of chronic hepatitis, the risk of hepatic failure and hepatocellular carcinoma worsen the prognosis directly<sup>5</sup>. To date, over 50 AGL mutations have been discovered in GSD3<sup>12,13</sup>. Recently four rare missense mutations (L620P, R1147G, Y1445ins and G1448R) were also identified and found that they alter diverse cellular functions<sup>14</sup>. Prenatal diagnosis and carrier detection is possible with the help ofidentification of the highly informative DNA polymorphic marker in the AGL gene<sup>15</sup>.

### Conflict of interest: None

### References

- Goldberg T, Slonim AE. Nutrition therapy for hepatic glycogen storage disease. J Am Diet Assoc 1993; 12: 1423-30.
- Forbes G. Glycogen Storage Disease. Report of a case with abnormal glycogen structure in liver and skeletal muscle. J Pediatr 1953;42:645-52.
- Illingworth B, Cori G. Structure of glycogens and amylopectins III. Normal and abnormal human glycogen. J Biol Chem 1952;199:653-59.
- Illingworth B, Cori G, Cori C. Amylo-1,6-glucosidase in muscle tissue in generalized glycogen storage disease. J Biol Chem 1956;218:123-30.
- Haagsma EB, Smit GP, Niezen KE, Gouw AS, Meerman L, Slooff MJ. Type IIIb glycogen storage disease associated with

- end-stage cirrhosis and hepatocellular carcinoma. Hepatology 1997; 25: 537-40.
- Coleman RA, Winter HS, Wolf B, Chen YT. Glycogen debranching enzyme deficiency: Long term study of serum enzyme activities and clinical features. J Inherit Metab Dis 1992; 15: 869-81.
- Hug G, Krill CE Jr, Perrin EV, Guest GM. Cori's disease (amylo-1-6 glucosidase deficiency). N Engl J Med 1963; 268: 113-18.
- 8. Genuth SM, Klein L, Rabinovich S, King KC.Osteomalacia accompanying chronic anticonvulsant therapy. J Clin Endocrinol Metab 1972;35(3):378-86.
- Ding SH, De Barsy T, Brown BI, Coleman RA, Chen YT. Immunoblotanalysis of glycogen debranchingenzyme in different subtypes of glycogen storage disease type III. J Pediatr 1990; 116: 95-100.
- Fernandes J, Leonard JV, Moses SW. Glycogen storage disease: Recommendation for treatment. Eur J Pediatr 1988; 147: 226-28.
- Gremse DA, Bucurales JC, BalistreriWF. Efficacy of corn starch therapy in type III glycogen storage disease. Am J Clin Nutr 1990; 52: 671-74.
- Shen JJ, Chen YT. Molecular characterization of glycogen storage disease type III. Curr Mol Med 2002;2:167–75.
- Lucchiari S, Santoro D, Pagliarani S, Comi GP. Clinical, biochemical and genetic features of glycogen debranching enzyme deficiency. Acta Myol 2007;26:72–74.
- Cheng A, Zhang M, Okubo M, Omichi K, Alan R. Distinct mutations in the glycogen debranching enzyme found in glycogen storage disease type III lead to impairment in diverse cellular functions. Hum Mol Genet; 2009; 18(11): 2045–52.
- Shen J, Liu HM, McConkie-Rosell A, Chen YT. Prenatal diagnosis and carrier detection for glycogen storage disease. Prenat Diagn 1998;18:61-64.